

AXIAL MUSCULATURE LAB VIDEO RECORDING LINKS AND TERMINOLOGY LIST

Dr. Lisa Brinn

Video Recording Links for Muscles of Facial Expression and Mastication

- [Module 9 Video Exercise 19 Axial Musculature - Muscles of facial expression and mastication](#)

Facial Expression and Mastication Muscles

| Facial Expression Muscles | Mastication Muscles |
|----------------------------|---------------------|
| • buccinator | • temporalis |
| • levator labii superioris | • masseter |
| • orbicularis oris | |
| • depressor anguli oris | |
| • zygomaticus | |
| • orbicularis oculi | |
| • occipitofrontalis | |
| • epicranial aponeurosis | |

Lateral

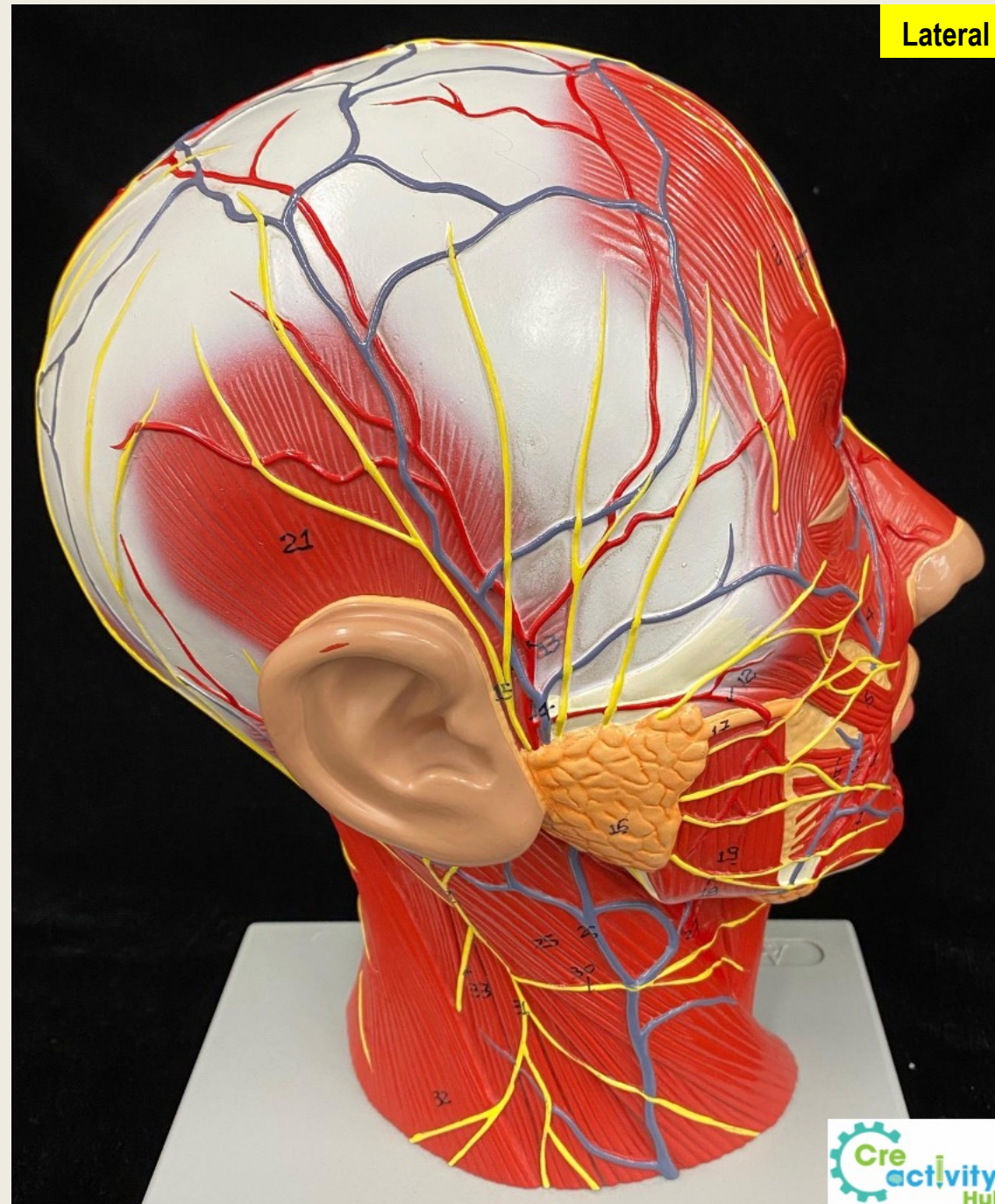

Antero-inferior



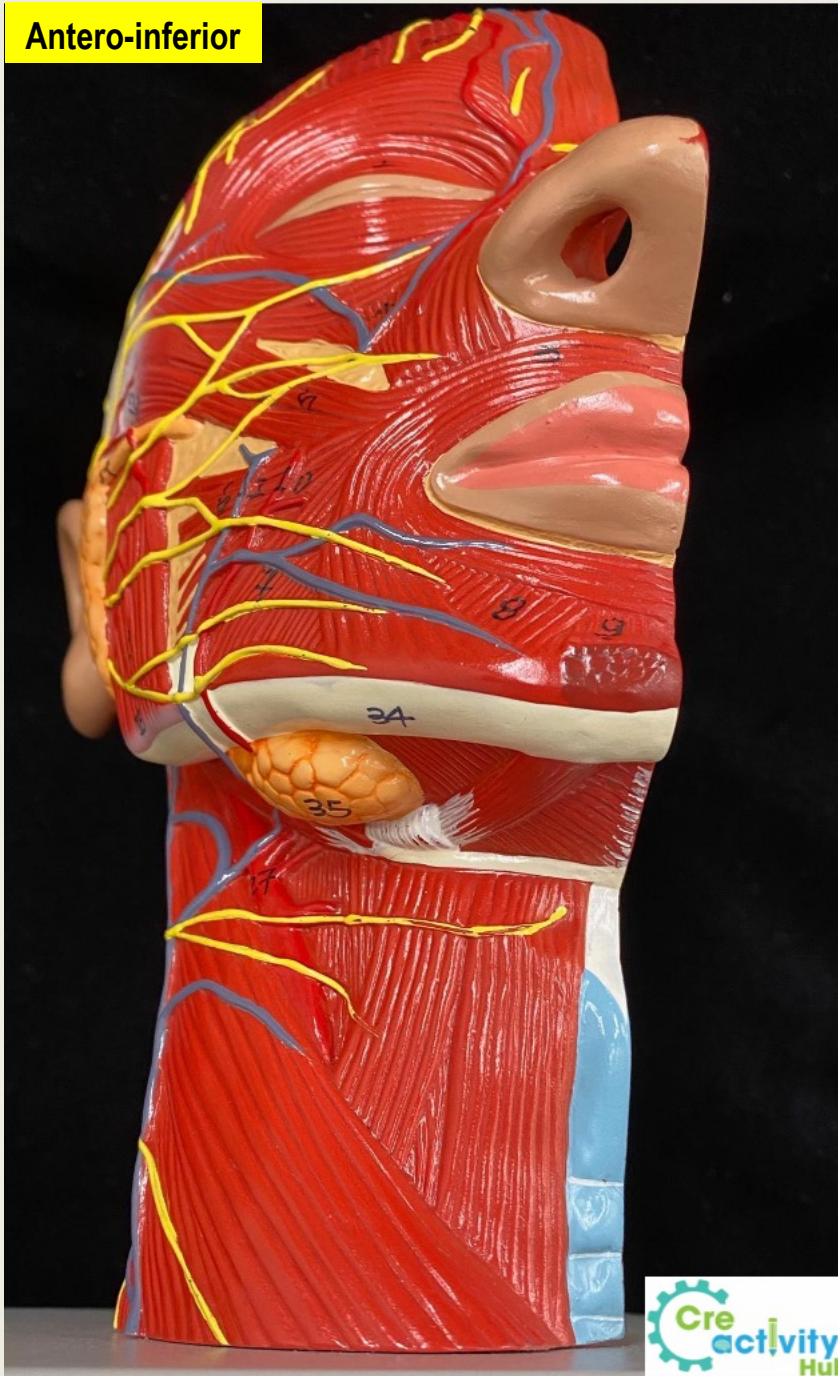

Anterior



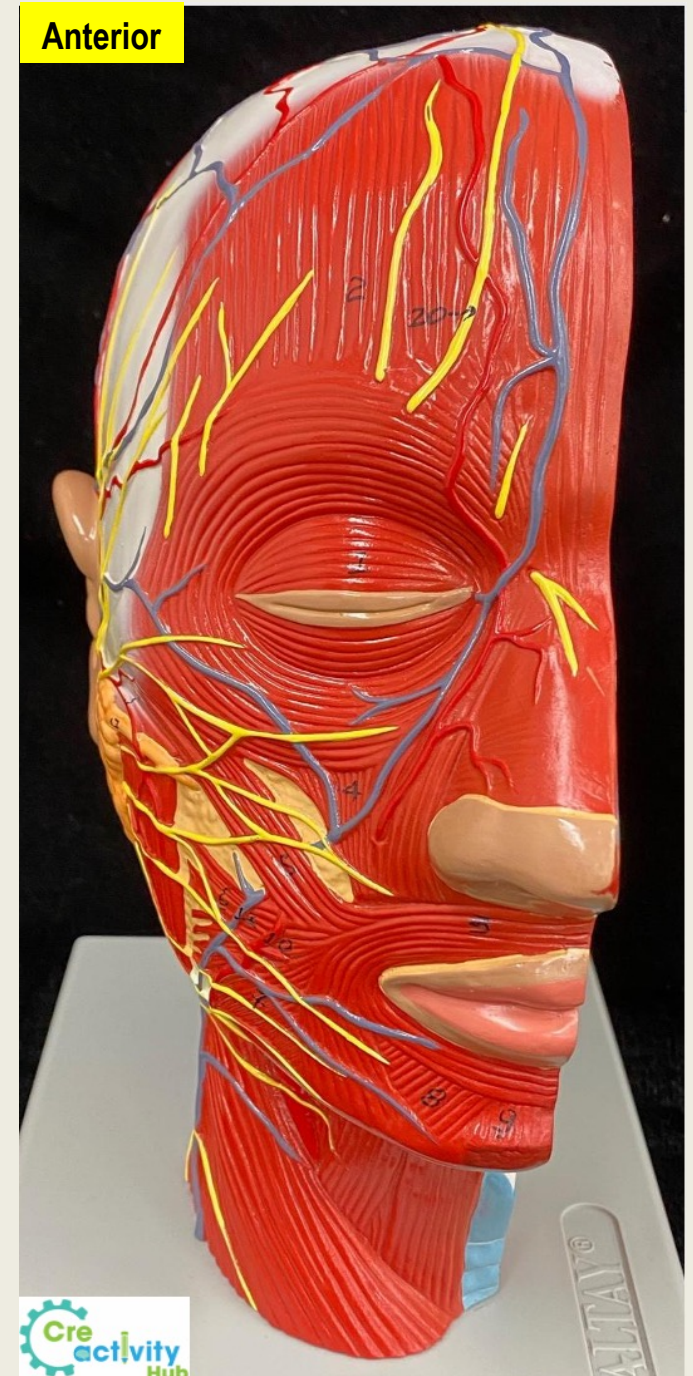

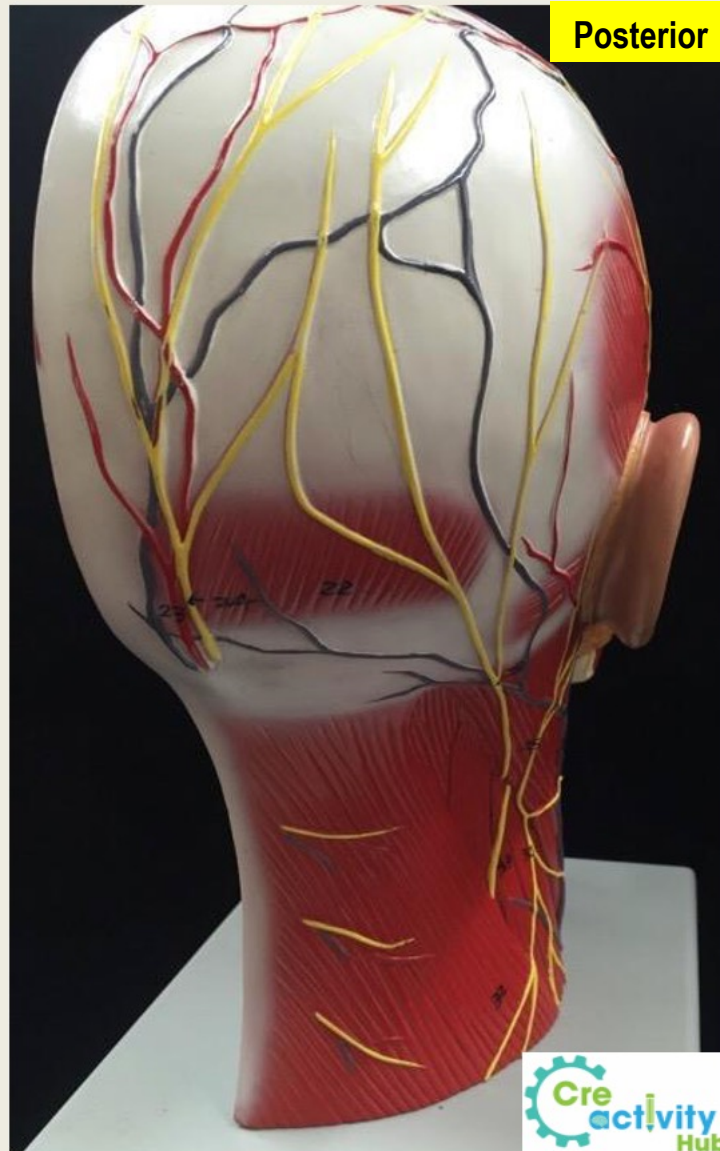

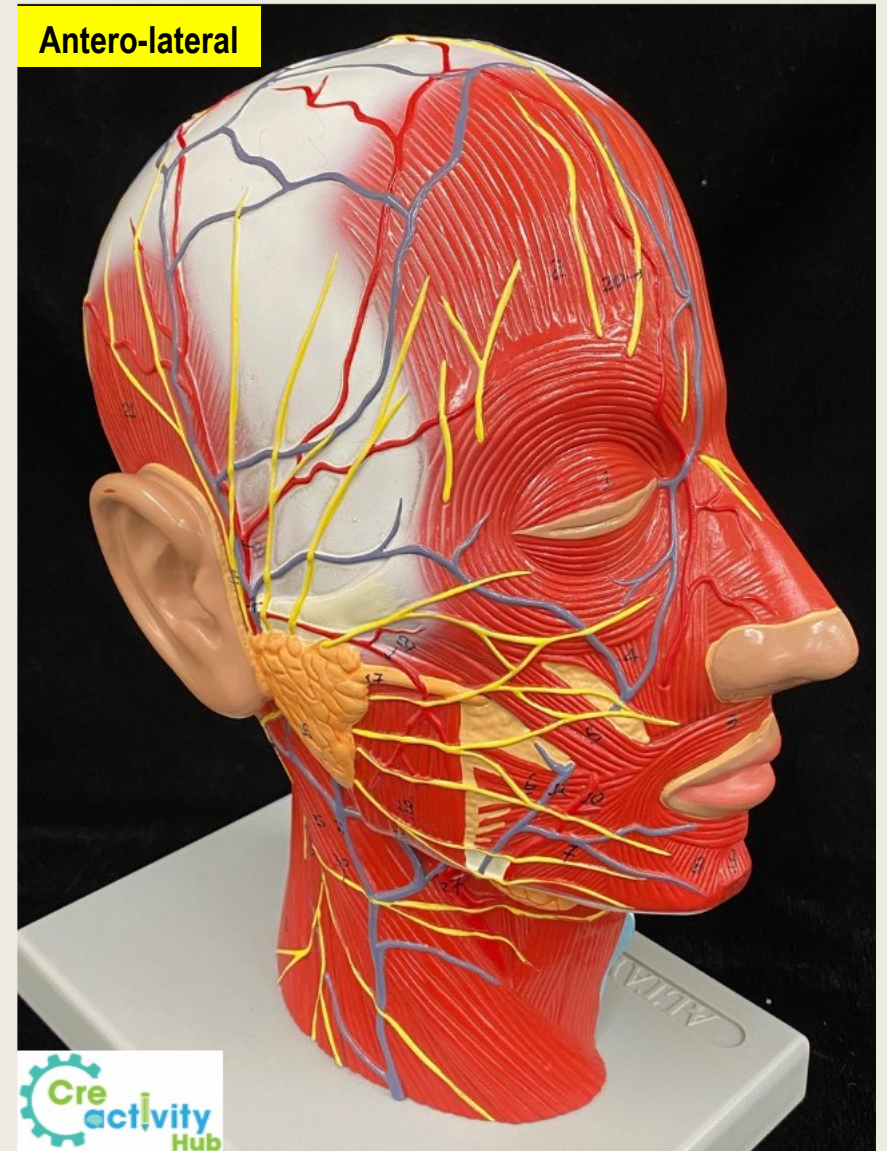

Video Recording Links for Extrinsic Eye Muscles

- [Module 9 Video Exercise 19 Axial Musculature - Extrinsic eye muscles](#)

Extrinsic Eye Muscles

- **superior rectus**
- **inferior rectus**
- **lateral rectus**
- **medial rectus**
- **superior oblique**
- **inferior oblique**



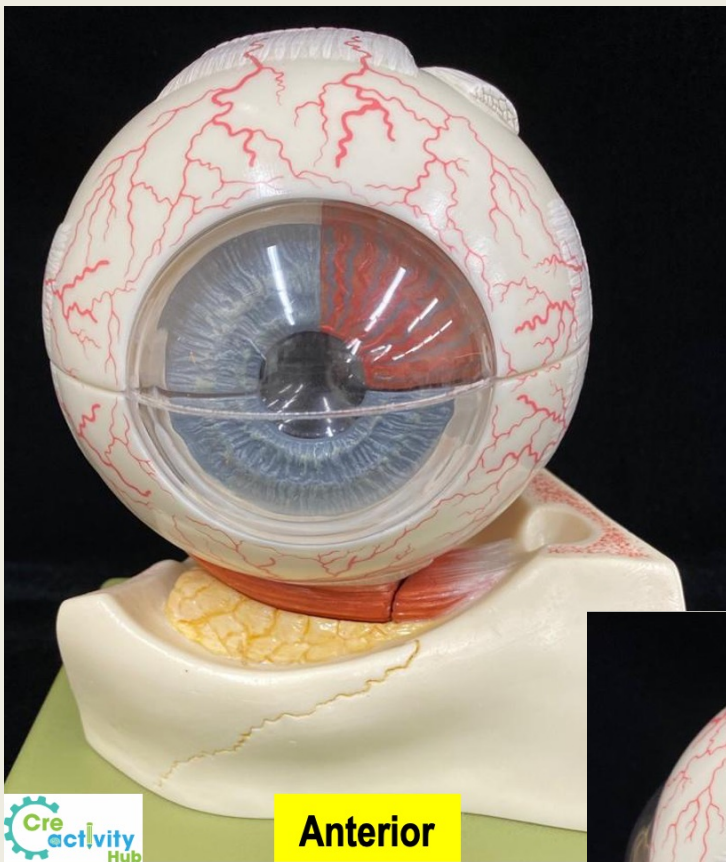

Anterior



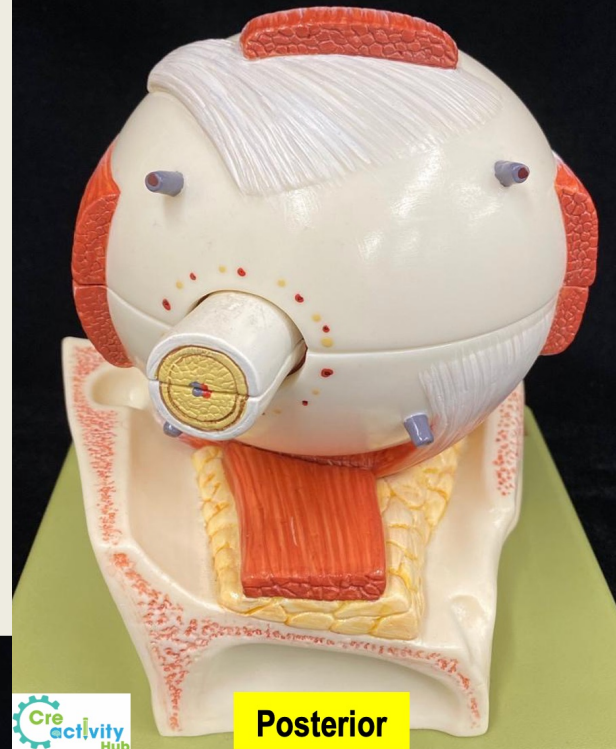

Posterior



Medial



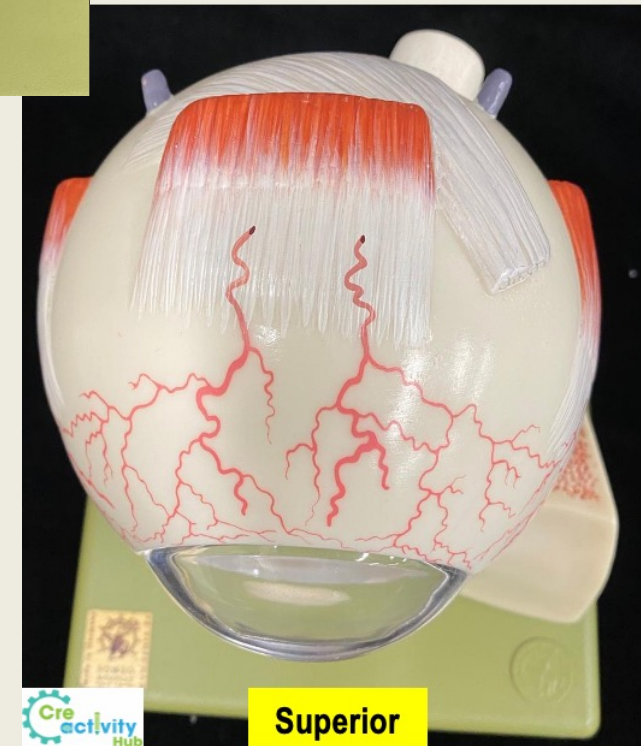

Superior



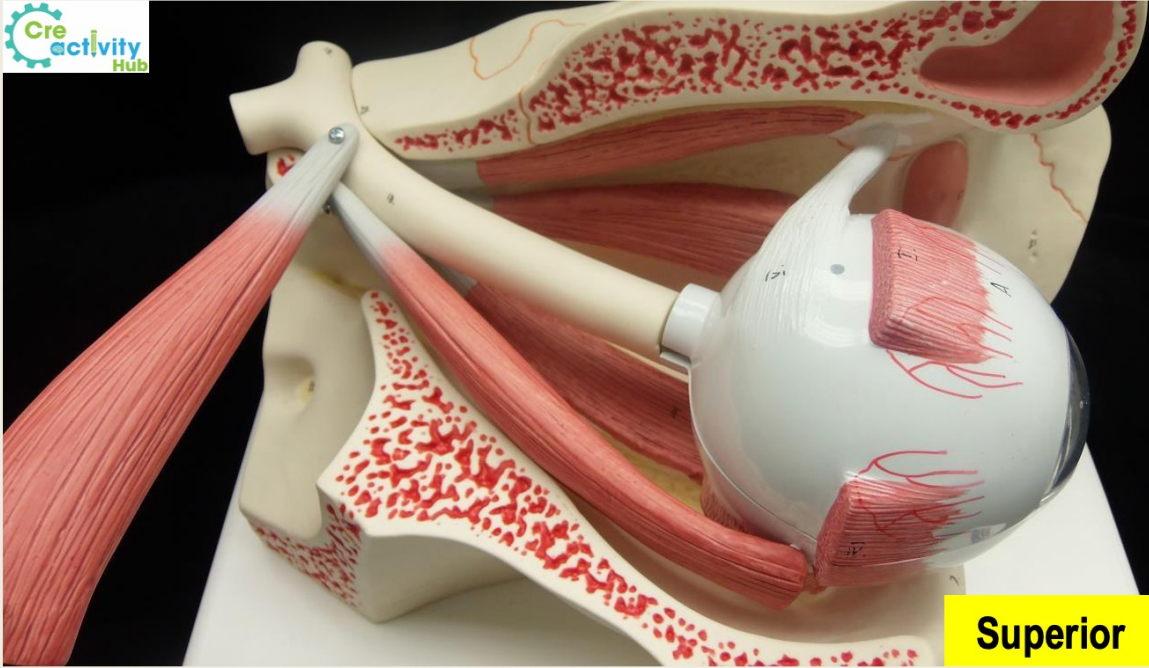

Superior



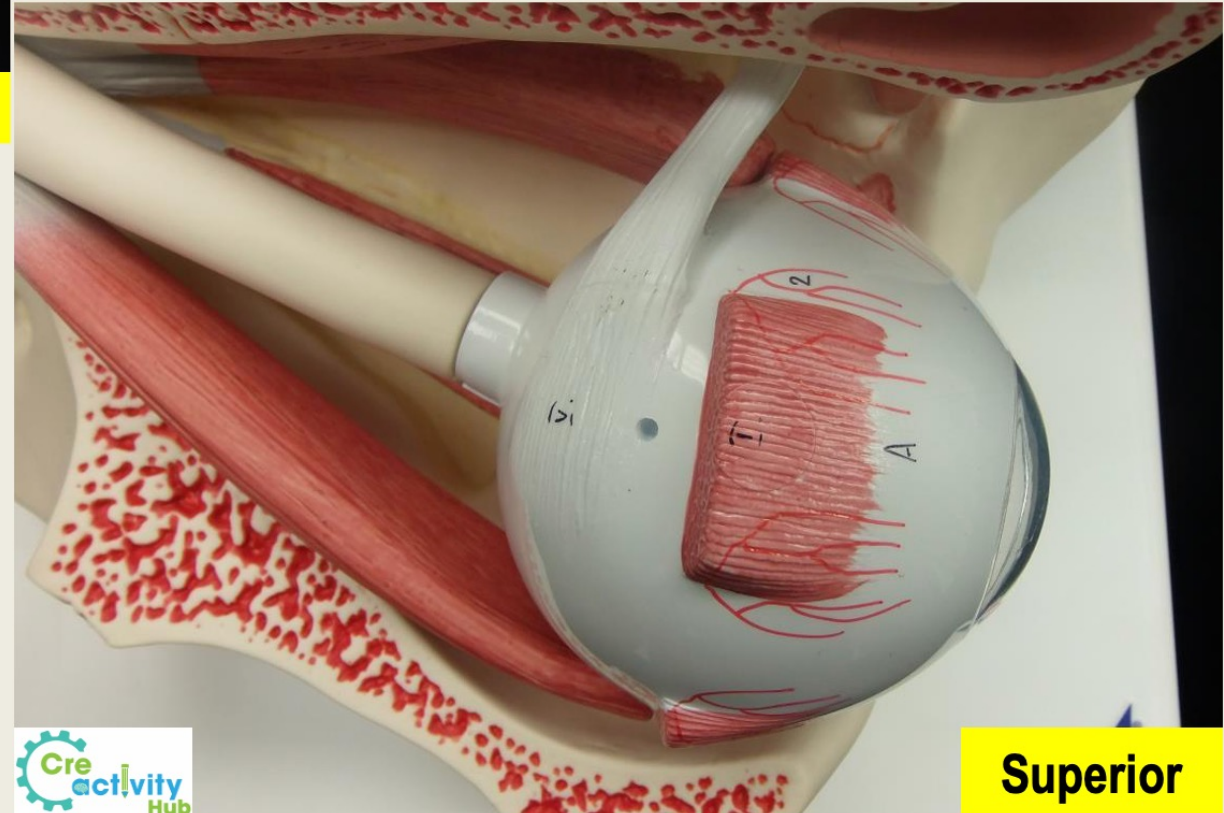

Superior

Video Recording Links for Neck Muscles

- [Module 9 Video Exercise 19 Axial Musculature - Muscles of the neck](#)

Neck Muscles and Hyoid Bone

- **digastric**
- **mylohyoid**
- **omohyoid**
- **sternohyoid**
- **stylohyoid**
- **sternocleidomastoid**
- **trapezius**
- **splenius capitis**
- **scalene (anterior, middle, posterior)**

Lateral

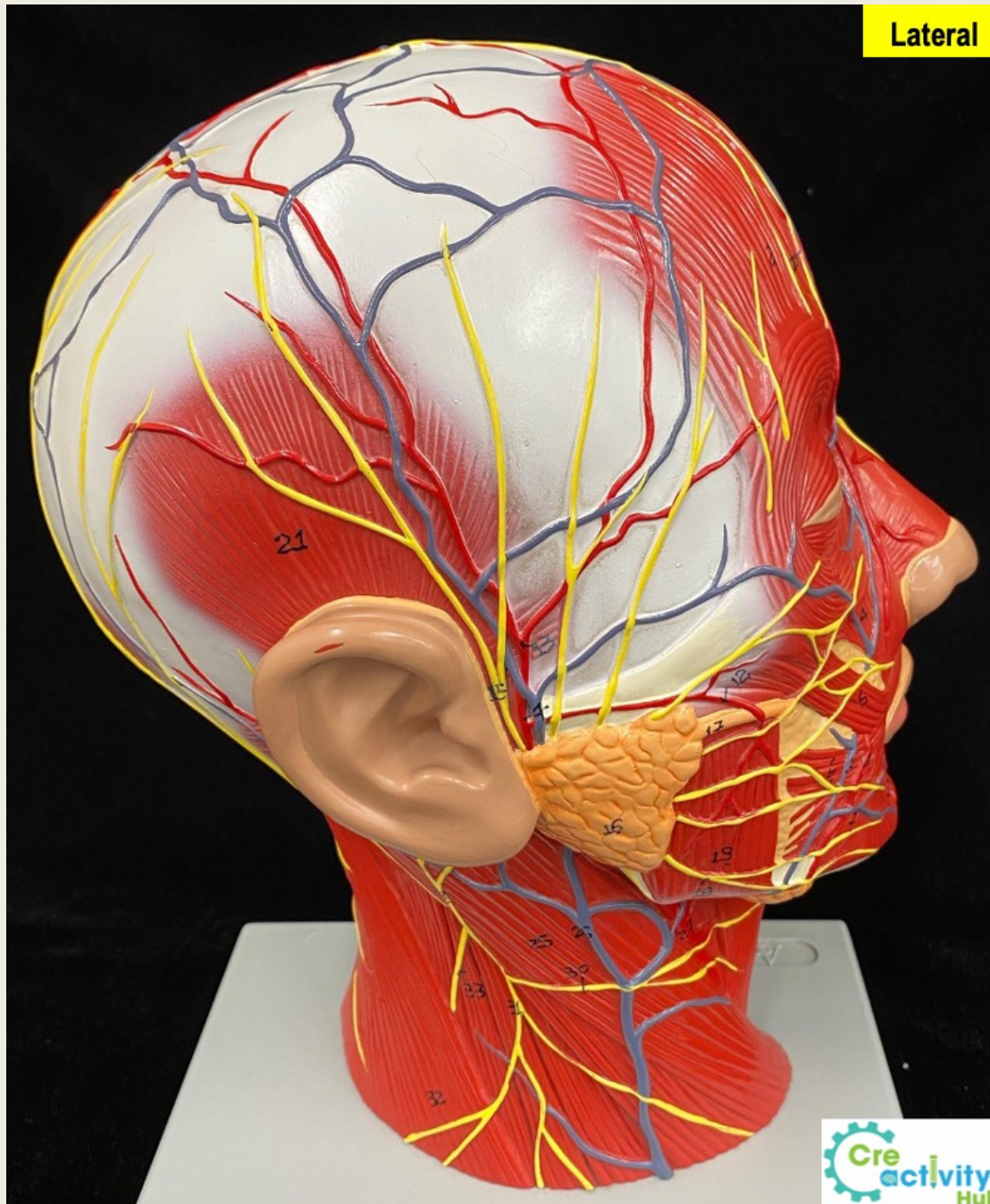

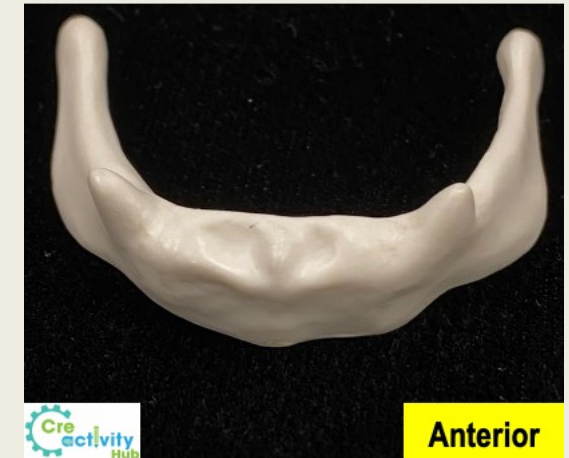

Anterior

Antero-inferior



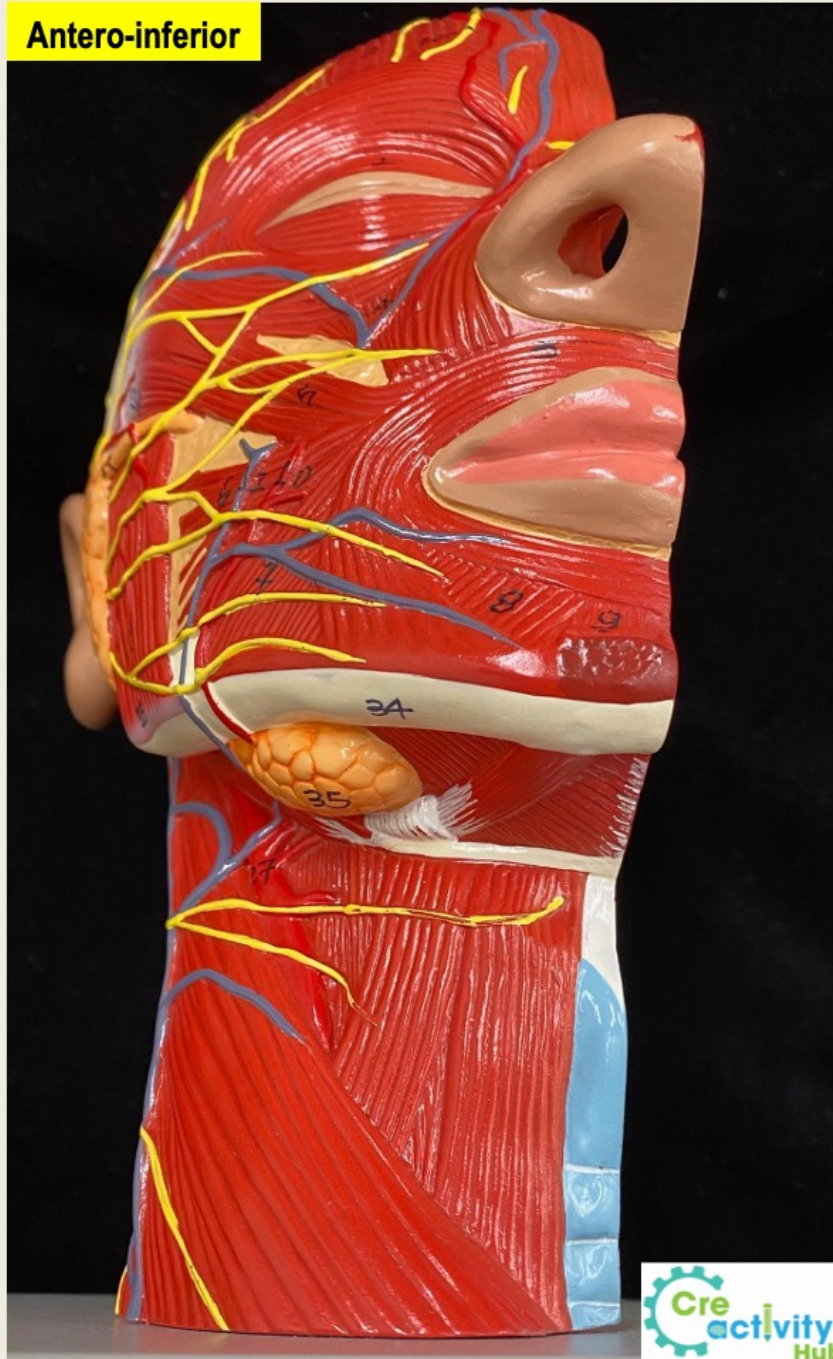

Anterior

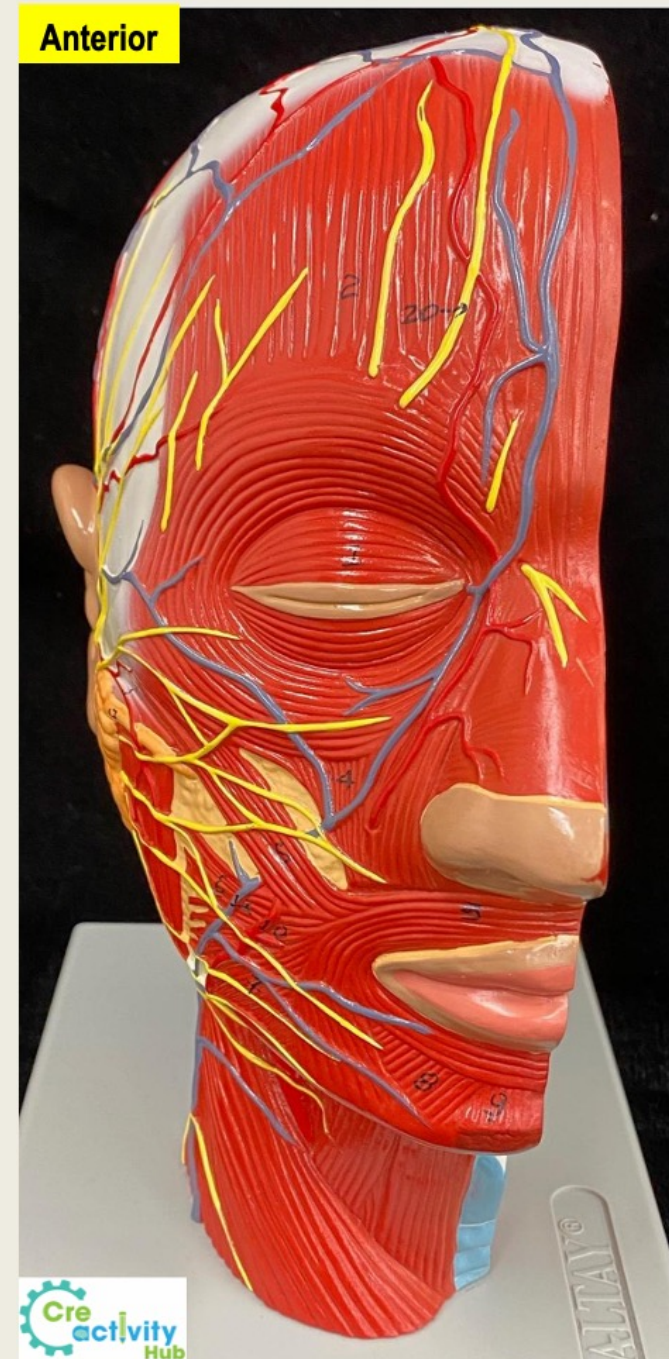

Posterior



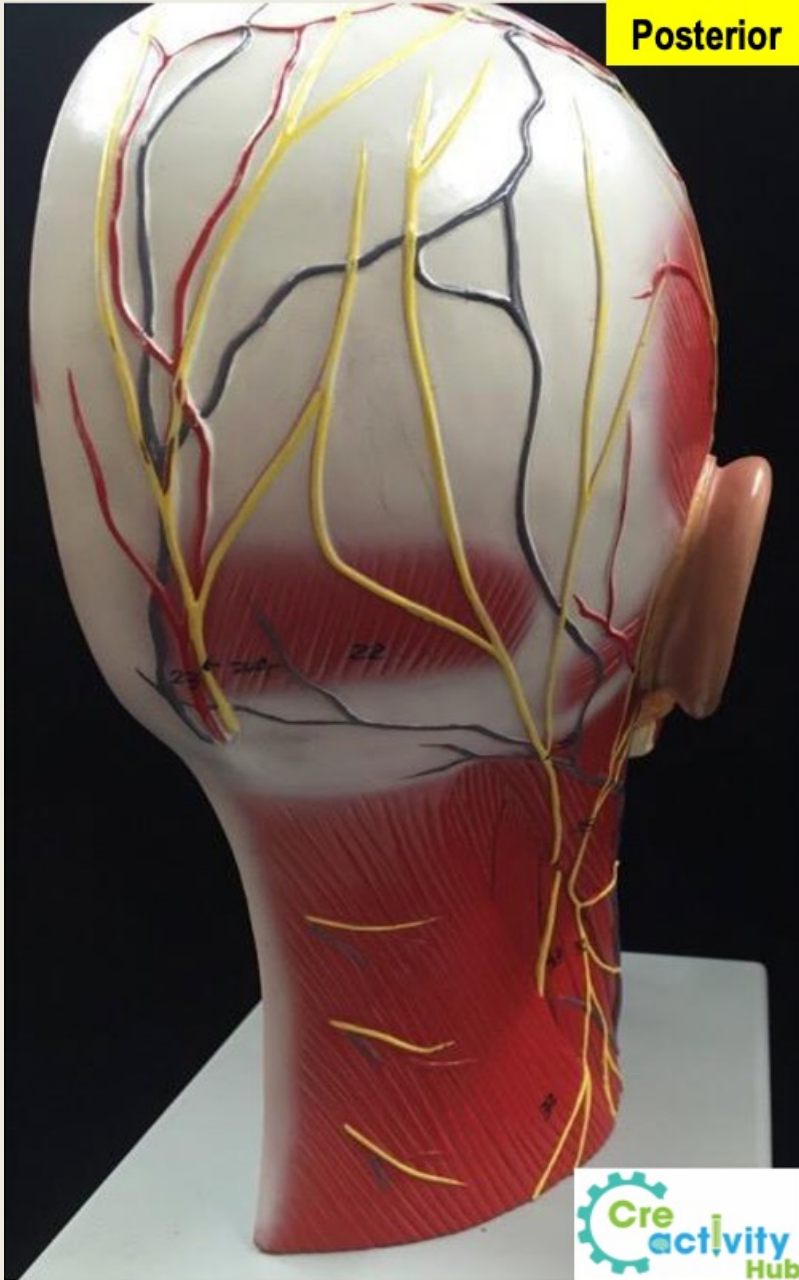

Antero-lateral



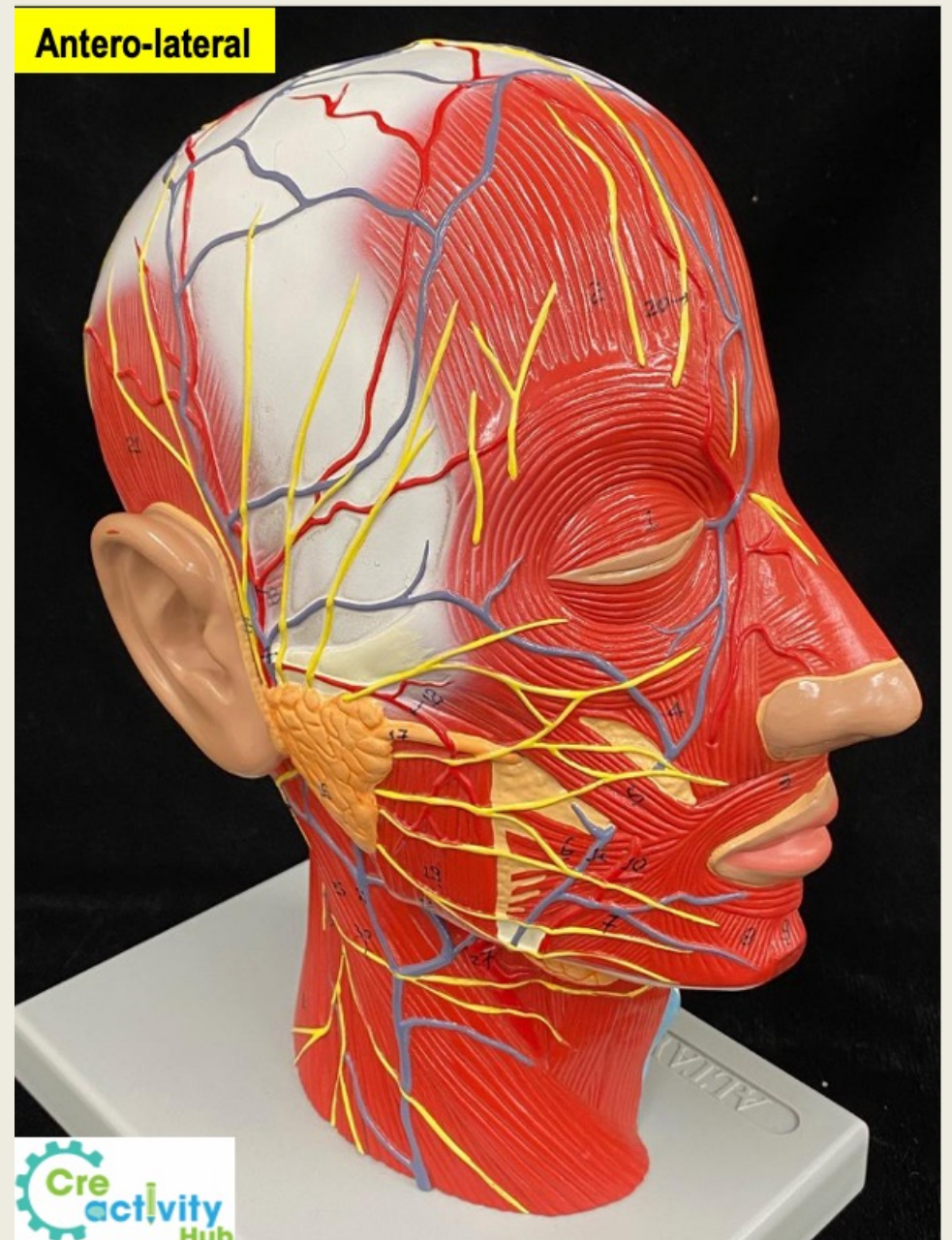

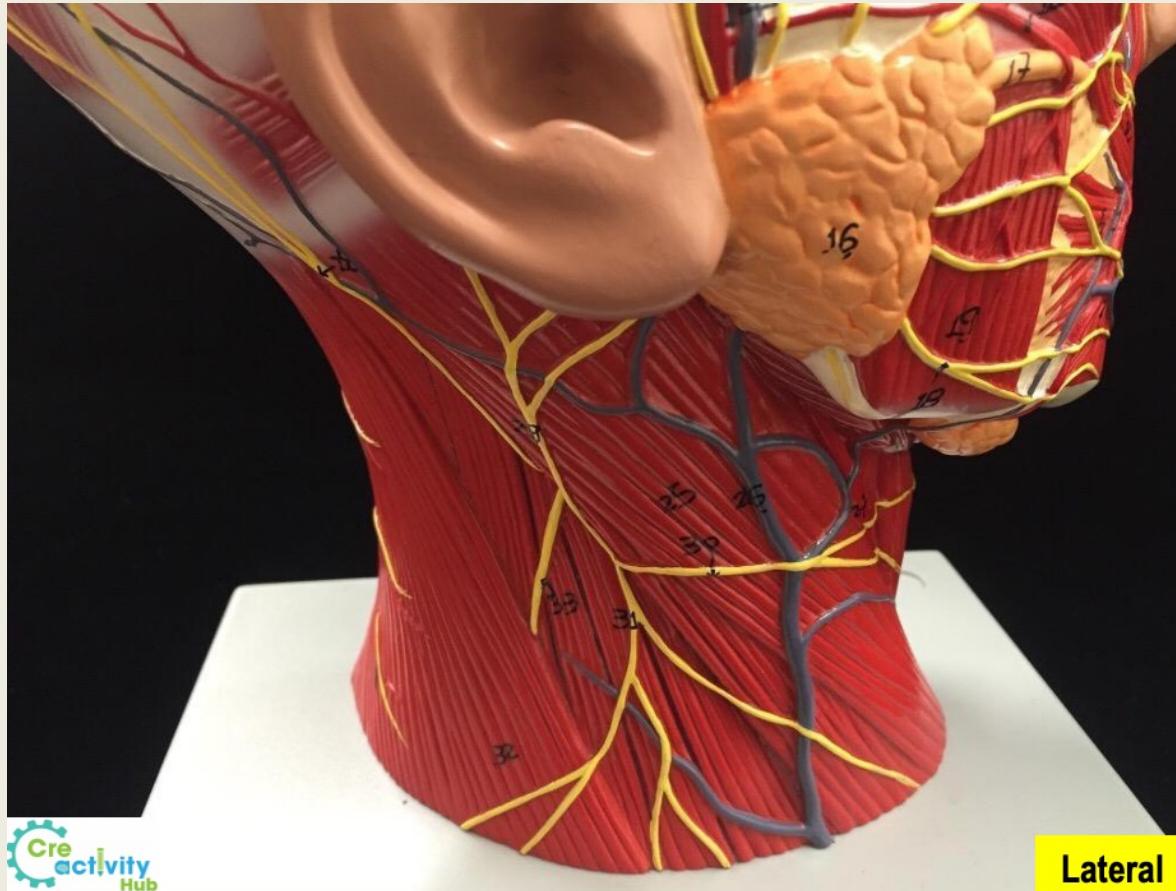

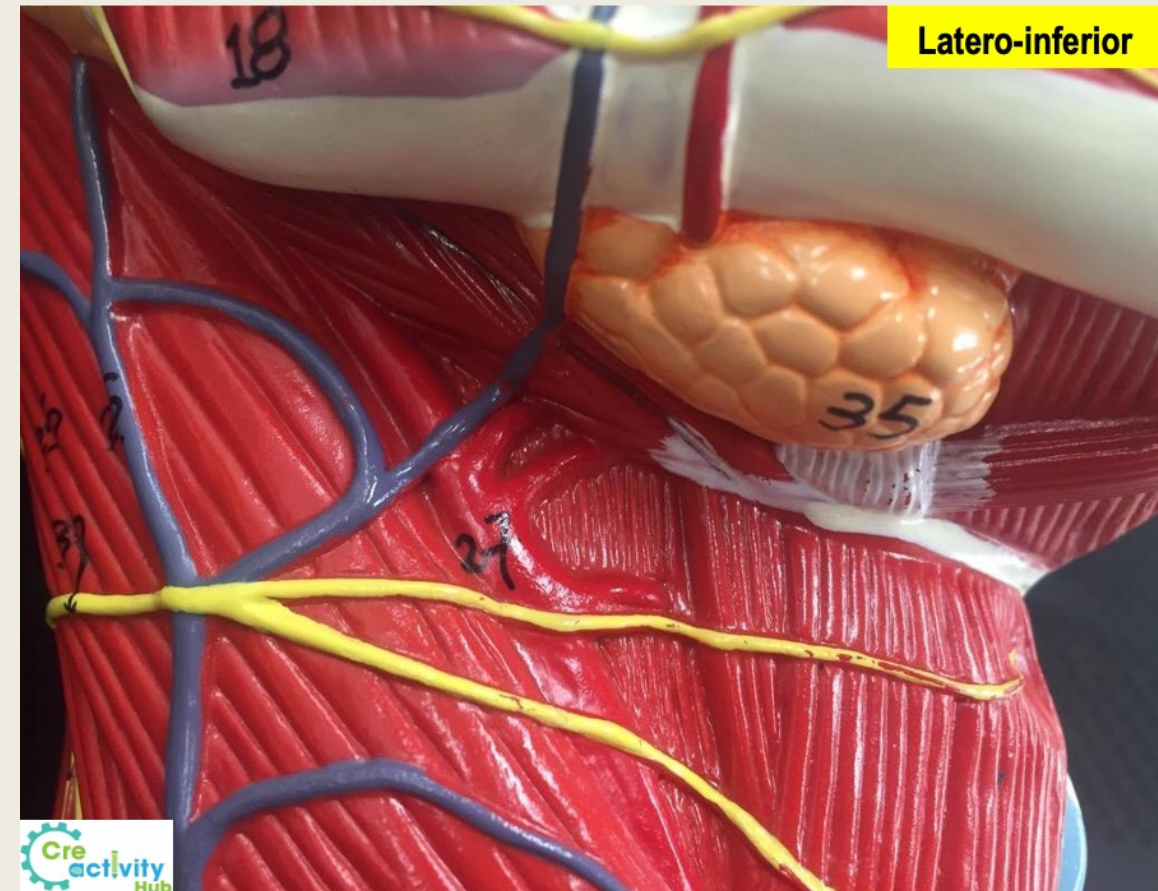

Video Recording Links for Trunk Muscles

- [Module 9 Video Exercise 19 Axial Musculature - Muscles of the lumbar region](#)
- [Module 9 Video Exercise 19 Axial Musculature - Muscles of the torso](#)
- [Module 9 Video Exercise 19 Axial Musculature - Muscles of the torso 2](#)
- [Module 9 Video Exercise 19 Axial Musculature - Muscles of the back](#)
- [Module 9 Video Exercise 19 Axial Musculature - Muscles of Trunk](#)

Anterior Trunk Muscles

- quadratus lumborum
- pectoralis major
- pectoralis minor
- external oblique
- internal oblique
- transversus abdominis
- psoas major
- iliacus
- diaphragm
- rectus abdominis
- serratus anterior







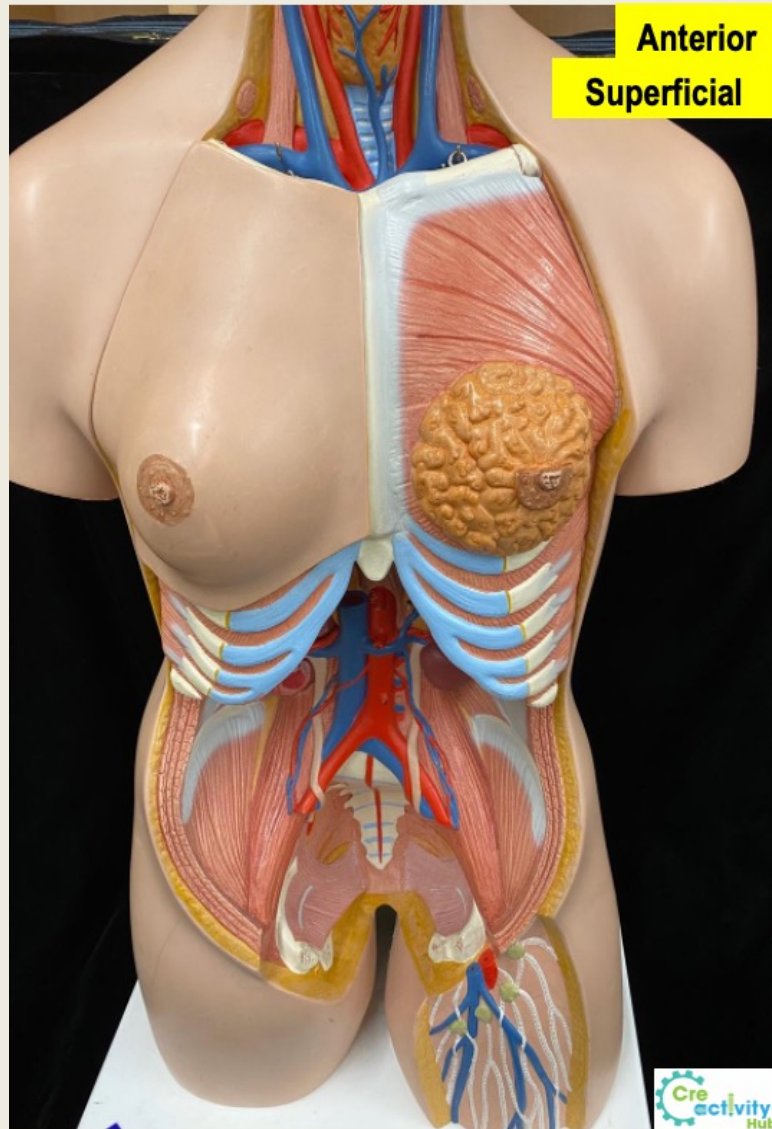

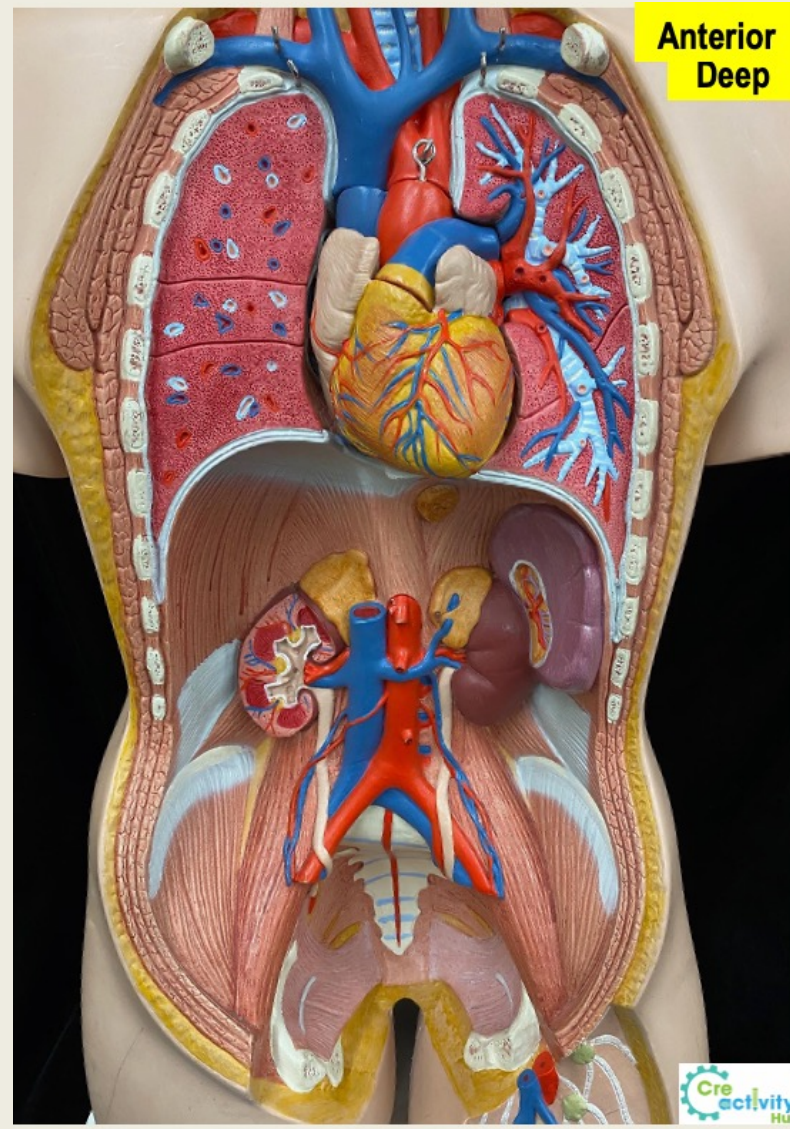

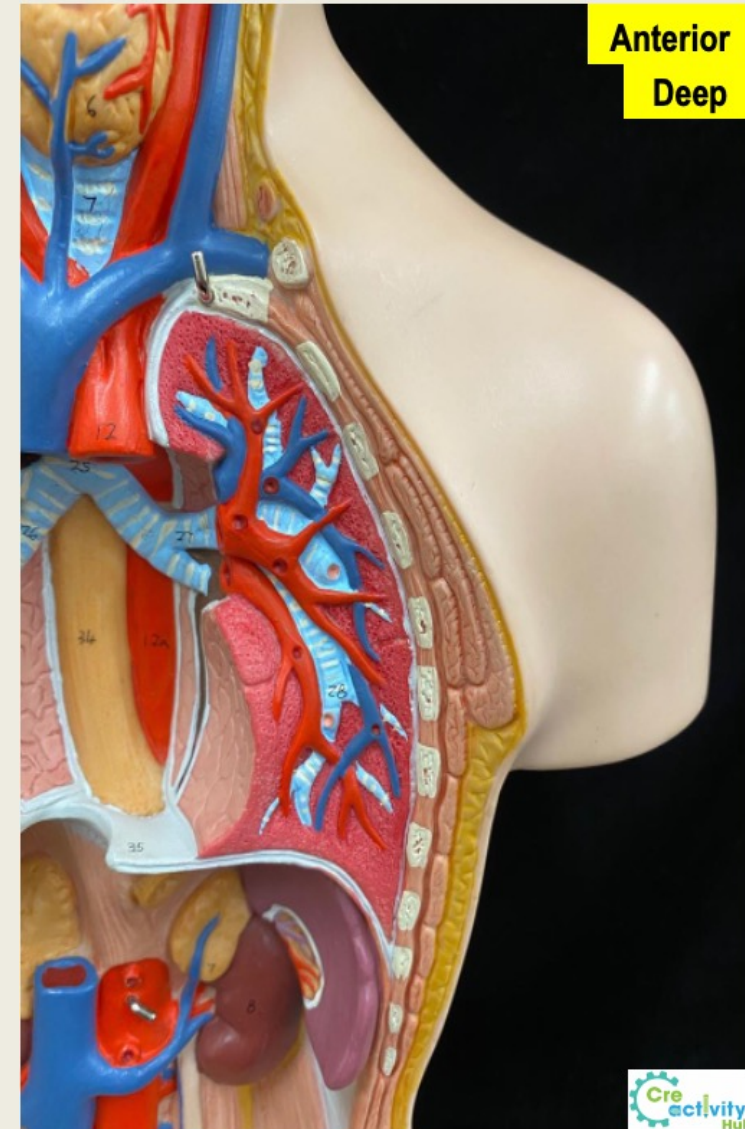

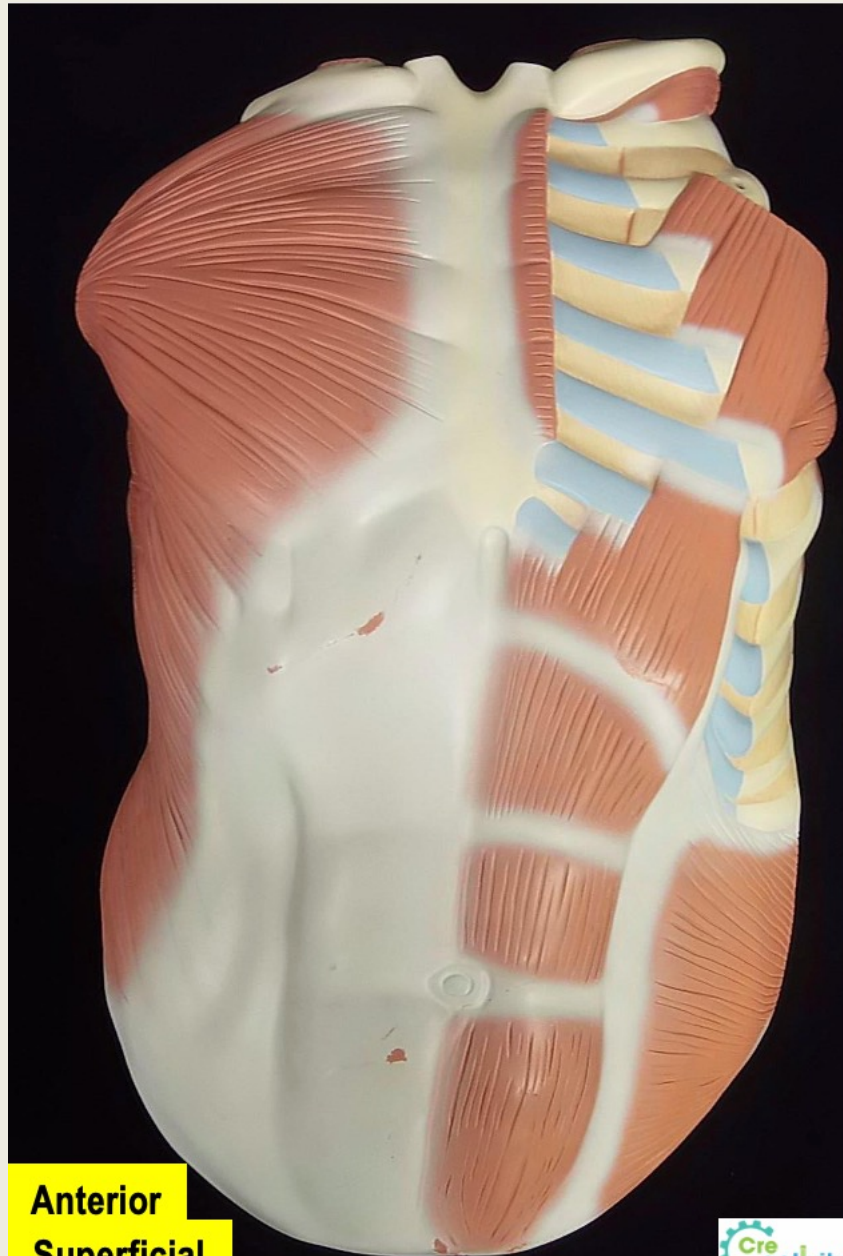

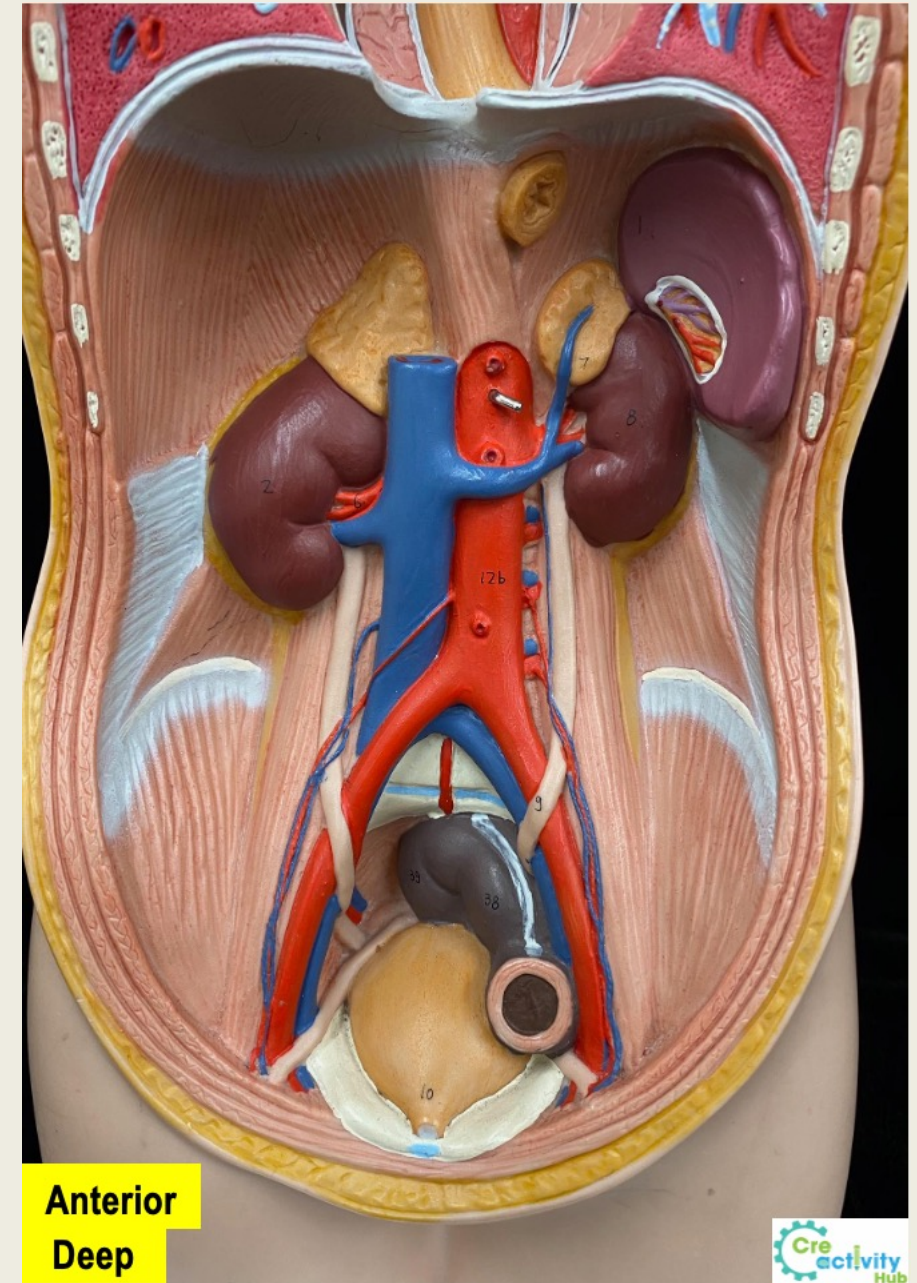

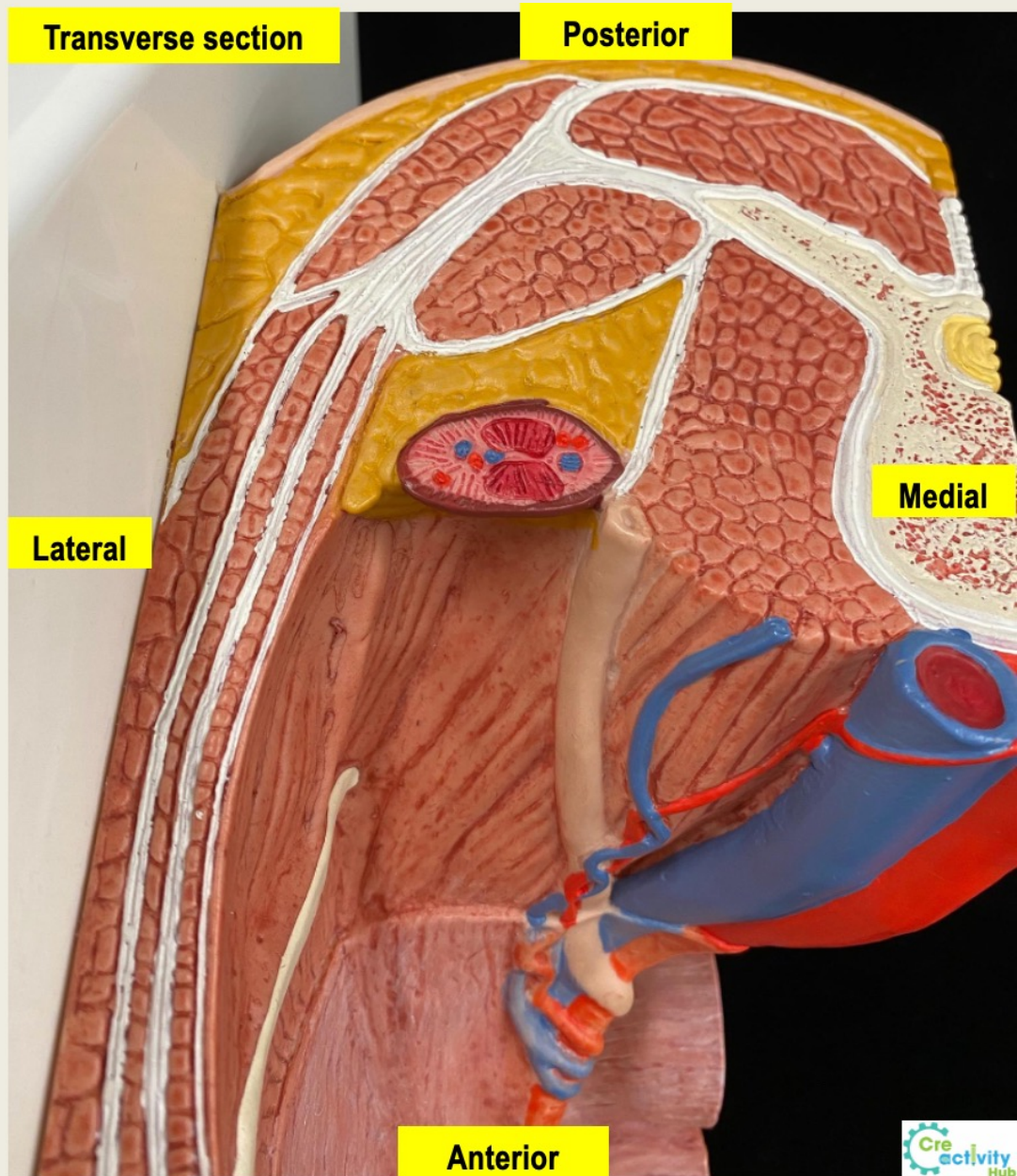

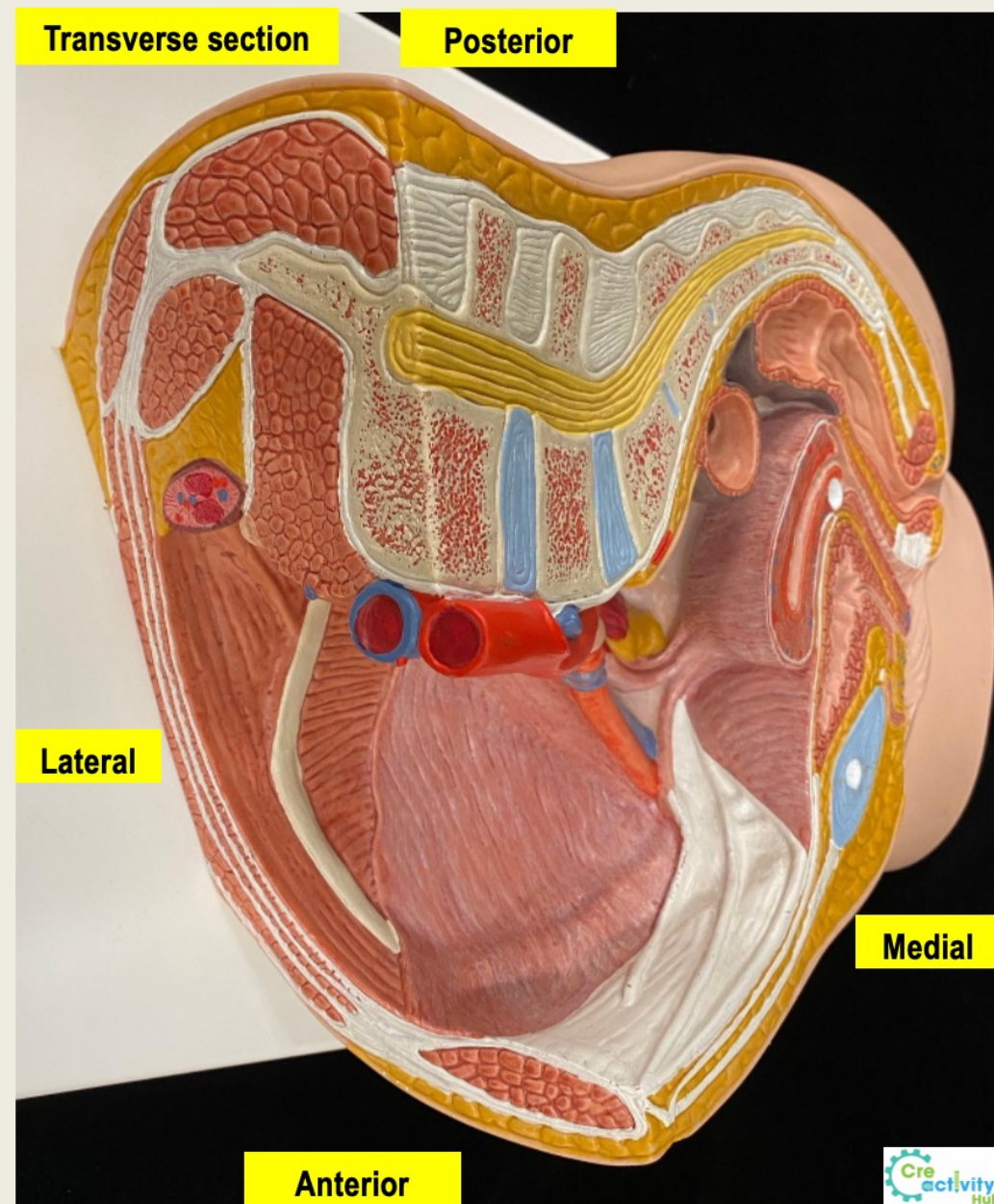

Posterior Trunk Muscles

- **splenius capitis**
- **erector spinae group**
 - **spinalis**
 - **longissimus**
 - **iliocostalis**
- **external intercostals**
- **internal intercostals**
- **serratus posterior**
- **rhomboid major**
- **rhomboid minor**
- **levator scapulae**
- **latissimus dorsi**

Posterior



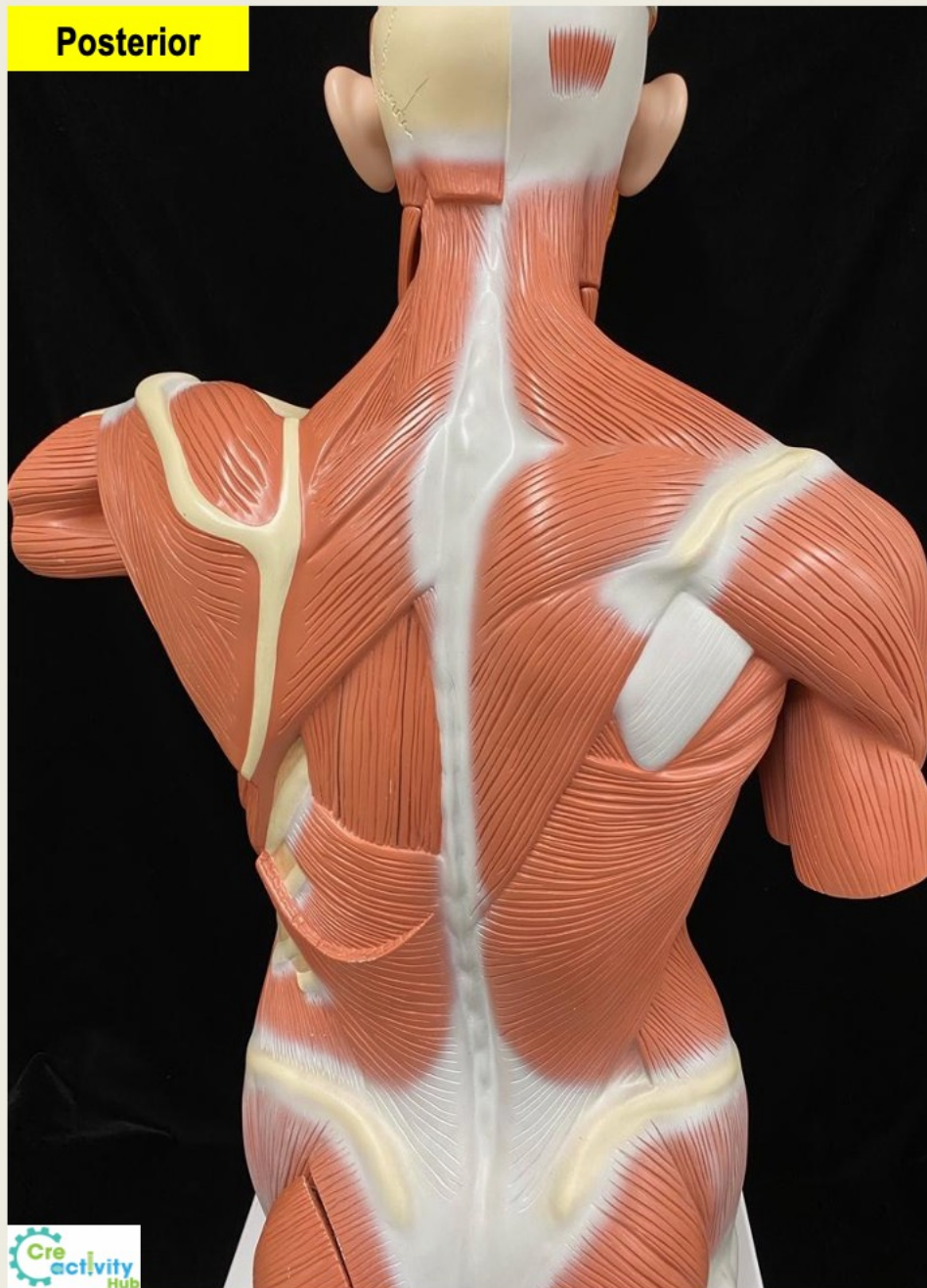

Posterior



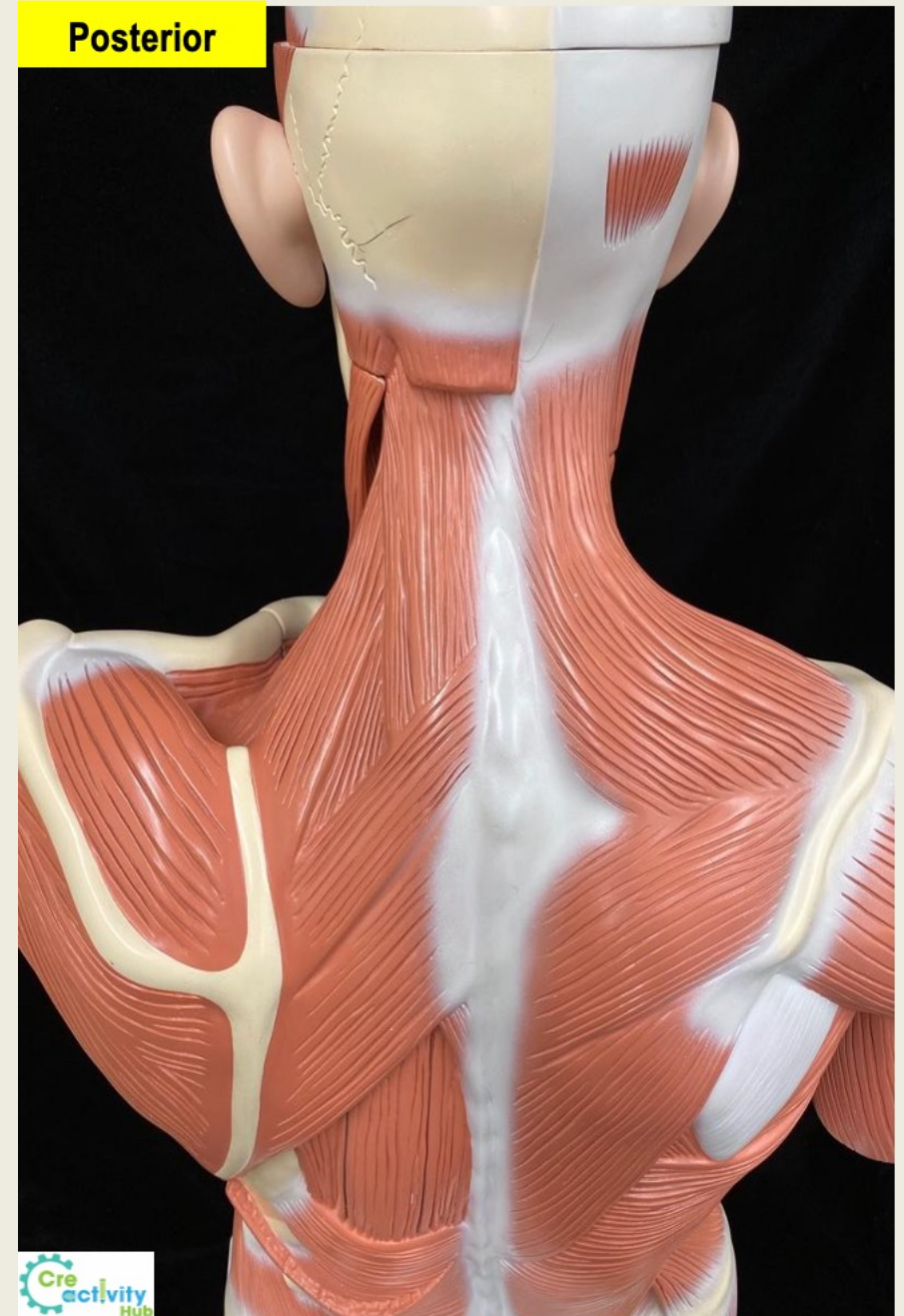

Postero-lateral right



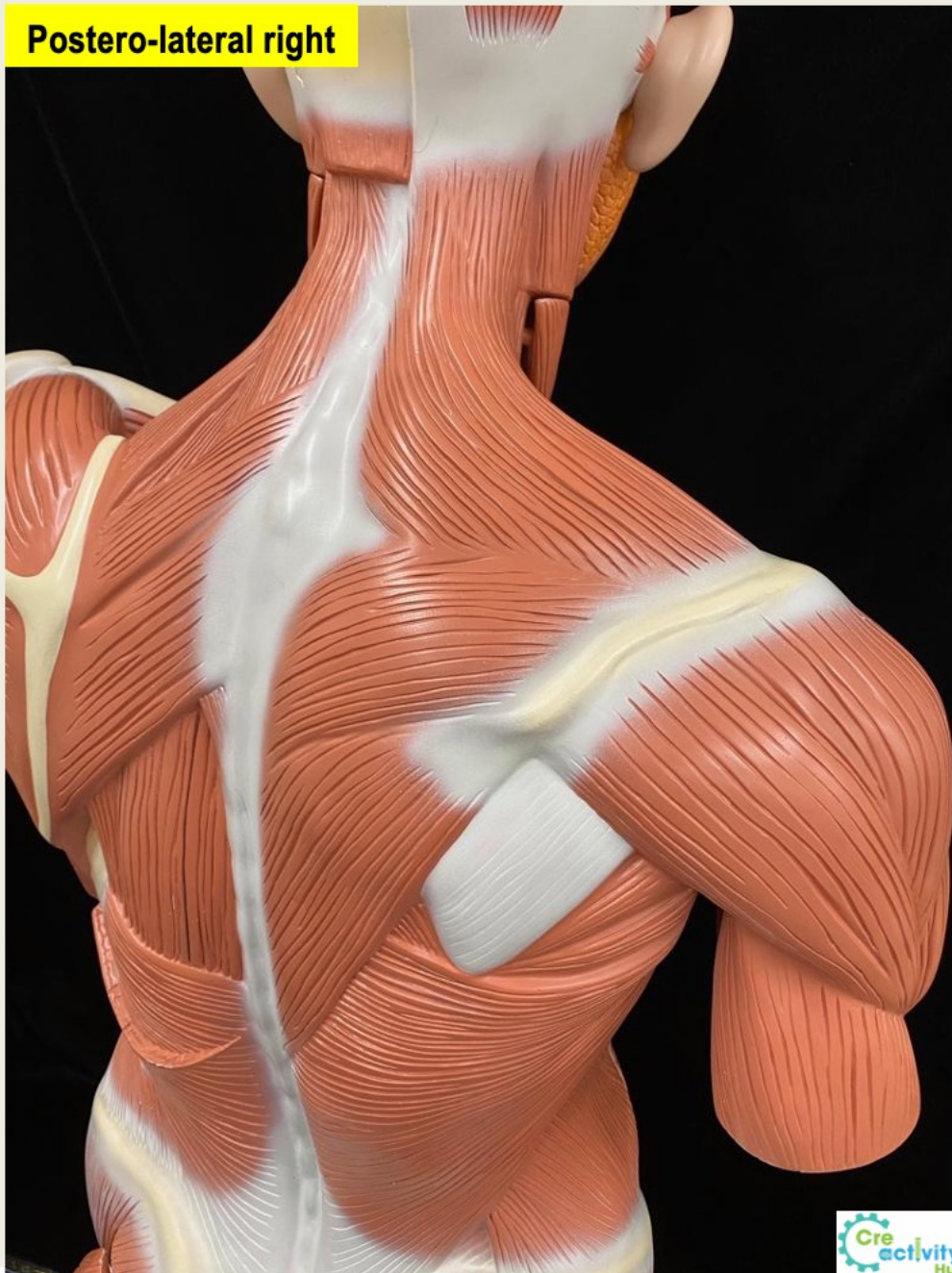

Postero-lateral left

